## **CLINICAL PRACTICE UPDATE**

# AGA Clinical Practice Update on the Diagnosis and Management of Atrophic Gastritis: Expert Review

Shailja C. Shah,<sup>1,2</sup> M. Blanca Piazuelo,<sup>3</sup> Ernst J. Kuipers,<sup>4</sup> and Dan Li<sup>5,6</sup>

<sup>1</sup>Gastroenterology Section, Veterans Affairs San Diego Healthcare System, La Jolla, California; <sup>2</sup>Division of Gastroenterology, University of California, San Diego, La Jolla, California; <sup>3</sup>Division of Gastroenterology, Hepatology, and Nutrition, Vanderbilt University Medical Center, Nashville, Tennessee; <sup>4</sup>Department of Gastroenterology and Hepatology, Erasmus MC University Medical Center, Rotterdam, the Netherlands; <sup>5</sup>Department of Gastroenterology, Kaiser Permanente Northern California, Santa Clara, California; and <sup>6</sup>Division of Research, Kaiser Permanente Northern California, Oakland, California

DESCRIPTION: The purpose of this Clinical Practice Update Expert Review is to provide clinicians with guidance on the diagnosis and management of atrophic gastritis, a common preneoplastic condition of the stomach, with a primary focus on atrophic gastritis due to chronic Helicobacter pylori infection-the most common etiology-or due to autoimmunity. To date, clinical guidance for best practices related to the diagnosis and management of atrophic gastritis remains very limited in the United States, which leads to poor recognition of this preneoplastic condition and suboptimal risk stratification. In addition, there is heterogeneity in the definitions of atrophic gastritis, autoimmune gastritis, pernicious anemia, and gastric neoplasia in the literature, which has led to confusion in clinical practice and research. Accordingly, the primary objective of this Clinical Practice Update is to provide clinicians with a framework for the diagnosis and management of atrophic gastritis. By focusing on atrophic gastritis, this Clinical Practice Update is intended to complement the 2020 American Gastroenterological Association Institute guidelines on the management of gastric intestinal metaplasia. These recent guidelines did not specifically discuss the diagnosis and management of atrophic gastritis. Providers should recognize, however, that a diagnosis of intestinal metaplasia on gastric histopathology implies the diagnosis of atrophic gastritis because intestinal metaplasia occurs in underlying atrophic mucosa, although this is often not distinctly noted on histopathologic reports. Nevertheless, atrophic gastritis represents an important stage with distinct histopathologic alterations in the multistep cascade of gastric cancer pathogenesis. METHODS: The Best Practice Advice statements presented herein were developed from a combination of available evidence from published literature and consensus-based expert opinion. No formal rating of the strength or quality of the evidence was carried out. These statements are meant to provide practical advice to clinicians practicing in the United States.

#### **BEST PRACTICE ADVICE STATEMENTS**

**BEST PRACTICE ADVICE 1:** Atrophic gastritis is defined as the loss of gastric glands, with or without metaplasia, in the setting of chronic inflammation mainly due to *Helicobacter pylori* infection or autoimmunity. Regardless of the etiology, the diagnosis of atrophic gastritis should be confirmed by histopathology. **BEST PRACTICE ADVICE 2:** Providers should be aware that the presence of intestinal metaplasia on gastric histology almost invariably implies the diagnosis of atrophic gastritis. There should be a coordinated effort between

gastroenterologists and pathologists to improve the consistency of documenting the extent and severity of atrophic gastritis, particularly if marked atrophy is present. BEST PRACTICE ADVICE 3: Providers should recognize typical endoscopic features of atrophic gastritis, which include pale appearance of gastric mucosa, increased visibility of vasculature due to thinning of the gastric mucosa, and loss of gastric folds, and, if with concomitant intestinal metaplasia, light blue crests and white opaque fields. Because these mucosal changes are often subtle, techniques to optimize evaluation of the gastric mucosa should be performed. BEST PRACTICE ADVICE 4: When endoscopic features of atrophic gastritis are present, providers should assess the extent endoscopically. Providers should obtain biopsies from the suspected atrophic/metaplastic areas for histopathological confirmation and risk stratification; at a minimum, biopsies from the body and antrum/incisura should be obtained and placed in separately labeled jars. Targeted biopsies should additionally be obtained from any other mucosal abnormalities. BEST PRACTICE ADVICE 5: In patients with histology compatible with autoimmune gastritis, providers should consider checking antiparietal cell antibodies and antiintrinsic factor antibodies to assist with the diagnosis. Providers should also evaluate for anemia due to vitamin B-12 and iron deficiencies. BEST PRACTICE ADVICE 6: All individuals with atrophic gastritis should be assessed for *H pylori* infection. If positive, treatment of H pylori should be administered and successful eradication should be confirmed using nonserological testing modalities. BEST PRACTICE ADVICE 7: The optimal endoscopic surveillance interval for patients with atrophic gastritis is not well-defined and should be decided based on individual risk assessment and shared decision making. A surveillance endoscopy every 3 years should be considered in individuals with advanced atrophic gastritis, defined based on anatomic extent and histologic grade. BEST PRACTICE ADVICE 8: The optimal surveillance interval for individuals with autoimmune gastritis is unclear. Interval endoscopic surveillance should be considered based on individualized assessment and shared decision making. BEST **PRACTICE ADVICE 9:** Providers should recognize pernicious anemia as a late-stage manifestation of autoimmune gastritis that is characterized by vitamin B-12 deficiency and macrocytic anemia. Patients with a new diagnosis of pernicious anemia who have not had a recent endoscopy should undergo endoscopy with topographical biopsies to confirm corpus-predominant atrophic gastritis for risk stratification and to rule out prevalent gastric neoplasia, including neuroendocrine tumors. BEST PRACTICE ADVICE 10: Individuals with autoimmune gastritis should be screened for type 1 gastric neuroendocrine tumors with upper endoscopy. Small neuroendocrine tumors should be removed endoscopically, followed by surveillance endoscopy every 1–2 years, depending on the burden of neuroendocrine tumors. **BEST PRACTICE ADVICE 11:** Providers should evaluate for iron and vitamin B-12 deficiencies in patients with atrophic gastritis irrespective of etiology, especially if corpuspredominant. Likewise, in patients with unexplained iron or vitamin B-12 deficiency, atrophic gastritis should be considered in the differential diagnosis and appropriate diagnostic evaluation pursued. **BEST PRACTICE ADVICE 12:** In patients with autoimmune gastritis, providers should recognize that concomitant autoimmune disorders, particularly autoimmune thyroid disease, are common. Screening for autoimmune thyroid disease should be performed.

*Keywords:* Gastric Cancer; Gastric Intestinal Metaplasia; *Helicobacter pylori*; Screening; Surveillance; Early Cancer Detection; Endoscopy; Best Practice; Atrophic Gastritis.

A trophic gastritis (AG) is a preneoplastic condition defined by replacement of appropriate gastric glandular structures with connective tissue (nonmetaplastic atrophy) or a different, non-native epithelium (metaplastic atrophy) on a background of chronic inflammation.<sup>1-3</sup> AG is considered the first of a multistep precancerous cascade, with more advanced stages including gastric intestinal metaplasia (IM), dysplasia, and ultimately gastric adenocarcinoma.<sup>4</sup> The 2 most common etiologies of AG are chronic infection with *Helicobacter pylori* and autoimmunity, with the former recognized as the dominant etiology. It is important for providers to recognize the broad spectrum of clinical manifestations of AG, which includes both gastric and extragastric manifestations.<sup>5</sup>

### Epidemiology

The estimated prevalence of AG is up to 15% in US populations, and may be greater in specific populations with a higher baseline prevalence of *H pylori* or incidence of gastric adenocarcinoma, such as non-White racial/ethnic minority groups and early-generation immigrants from high-risk countries.<sup>6–12</sup> AG is typically asymptomatic and may go undiagnosed, or with nonspecific symptoms that may occur later in the course.<sup>13</sup> In addition, the inconsistent reporting of AG on histopathology contributes to the underdiagnosis of this condition. Based on a meta-analysis, the rate ratio of AG incidence in patients with vs without H pylori infection was 5.0 (95% confidence interval, 3.1-8.3) and AG incidence was very low (<1% annually) among H pylori-uninfected individuals, supporting the strong relationship between *H pylori* and AG.<sup>10</sup> Other risk factors for nonautoimmune AG include age, tobacco use, high-salt diet, and possibly chronic bile acid reflux.<sup>14,15</sup>

Autoimmune gastritis (AIG) is significantly less common than *H pylori*-associated AG (HpAG). The prevalence has been estimated to approximate 0.5%-2%, although this might be an overestimation.<sup>16-18</sup> The prevalence increases with age and the presence of other autoimmune diseases (eg, autoimmune thyroid diseases and type 1 diabetes mellitus).<sup>19</sup> For example, it is estimated that up to one-third

Gastroenterology Vol. 161, No. 4

Women have a higher prevalence of AIG compared to men. In marked contrast to HpAG, racial and ethnic variation is not prominent in AIG.<sup>19</sup> Pernicious anemia (PA)—a late-stage complication of AIG characterized by megaloblastic anemia due to vitamin B-12 deficiency<sup>19</sup>—is even rarer, with an estimated prevalence of 0.15%–1%.<sup>18,21</sup>

## Natural History of Atrophic Gastritis as a Preneoplastic Condition

The estimates for the risk of progression from AG to high-grade dysplasia or gastric adenocarcinoma vary widely and reflect the heterogeneity of study populations and study design. It is estimated that the risk of progression of AG to gastric adenocarcinoma ranges from 0.1 % to 0.3 % per year (similar to the estimated rate of malignant progression from nondysplastic Barrett's esophagus or low-risk colorectal adenomas), but may be higher, depending on AG severity, extent, concomitant IM, and other factors.<sup>22–24</sup> As a latestage manifestation of AIG, the diagnosis of PA identifies patients who have had corpus-predominant AG for at least several years. One meta-analysis of 27 studies demonstrated a nearly 7-fold significantly higher relative risk of gastric cancer in patients with vs without PA; although most individual studies suggest a 2- to 4-fold higher risk.<sup>25</sup>

Patients with chronic AG, particularly AIG given the corpus-predominant atrophy, are also at increased risk of type I NETs.<sup>26</sup> These tumors develop as a consequence of the parietal cell loss, which leads to reduced gastric acid secretion and downstream persistent hypergastrinemia, enterochromaffin-like cell (ECL) hyperplasia, and, in a small percentage, ECL dysplasia and gastric NETs.<sup>27</sup> Based on longitudinal cohort studies, the incidence rate of type I gastric NETs in patients with chronic AG is estimated as 0.4–0.7% per year,<sup>26,28</sup> with variability across the literature.<sup>29–31</sup>

## Histopathologic Features of Atrophic Gastritis

The pathogenesis of AG involves the interaction between environmental and genetic determinants to a varying extent depending on the primary trigger, namely *H pylori* infection vs autoimmunity. In some individuals, chronic *H pylori* gastritis can advance to atrophy (loss of gastric glands) with or without replacement by metaplastic epithelium. In AIG, autoantibodies against parietal cells and intrinsic factor along with T-cell-mediated destruction of the gastric

Abbreviations used in this paper: AG, atrophic gastritis; AIG, autoimmune gastritis; BPA, Best Practice Advice; ECL, enterochromaffin-like; ESGE, European Society of Gastrointestinal Endoscopy; HD-WLE, high-definition white-light endoscopy; HpAG, *Helicobacter pylori*-associated atrophic gastritis; IFA, intrinsic factor antibody; IM, intestinal metaplasia; LBC, light blue crest; NBI, narrow-band imaging; OLGA, Operative Link for Gastritis Assessment; OLGIM, Operative Link for Gastric Intestinal Metaplasia Assessment; PA, pernicious anemia; PCA, parietal cell antibody; PG, pepsinogen.

Most current article

oxyntic mucosa leads to the characteristic pattern of corpuspredominant atrophy with antral sparing that distinguishes AIG from HpAG. That said, overlap exists between these phenotypes, both related to pathogenesis (eg, molecular mimicry between *H pylori* antigens and the gastric H+/K+ATPase has been proposed as a trigger for AIG<sup>19,32</sup>) and clinical considerations.<sup>19</sup> Regardless of the etiology, the diagnosis of AG should be confirmed by histopathology (Figure 1*A*-*H*) (Best Practice Advice [BPA] 1).

AG is a slow process, in which, after years of mucosal inflammation, gastric glands gradually decrease in size and may disappear completely. The glands may be replaced with connective tissue (nonmetaplastic atrophy, usually referred to as atrophy) or with a different type of epithelium (metaplastic atrophy, ie, IM or pseudopyloric metaplasia). IM is the most frequently diagnosed histopathologic manifestation of AG.

In HpAG, atrophic changes arise initially in the incisura and the antrocorporal transitional mucosa as small foci with loss of glands and IM. Over time, these foci coalesce to form larger patches of atrophic/metaplastic mucosa along the lesser curvature and the antrum, and eventually spread to the corpus/fundus, followed by the loss of gastric acidity. In AIG, the typical histologic manifestation is corpuspredominant AG, with destruction of individual oxyntic glands by lymphocytes.<sup>33</sup> In both conditions, there may be progressive loss of oxyntic glands, and increasingly prominent pseudopyloric and IM. ECL hyperplasia and type 1 gastric NETs can develop, indicating a state of hypergastrinemia.<sup>34,35</sup> If antral atrophy is seen in AIG, concomitant HpAG should be considered. If the anatomic location of the biopsies is uncertain, special stains (eg, gastrin [antrum], pepsinogen I [corpus]) may discriminate between antral mucosa and pseudopyloric metaplasia, which can be avoided if the biopsy specimens from the corpus and antrum/ incisura are placed in separate specimen jars following the updated Sydney protocol (discussed below).

In clinical practice, the ability to report AG depends on presentation of antral and corpus biopsy specimens in separate jars, and correct orientation of the specimens during the paraffin-embedding process. Of note, gastric IM is readily identified irrespective of mucosal thickness of the biopsy specimen and orientation.

Severity and topographic distribution of atrophic lesions are well-established determinants of gastric cancer risk. These prognosticators are incorporated in 2 classification systems for risk assessment: Operative Link for Gastritis Assessment (OLGA) and Operative Link for Gastric Intestinal Metaplasia Assessment (OLGIM) (see Supplementary Figure 1A and B for details).<sup>36,37</sup> Both OLGA and OLGIM are advocated by international guidelines for risk stratification of individuals diagnosed with precancerous gastric mucosal changes<sup>38,39</sup>; however, reporting of OLGA/OLGIM stage has not gained a foothold in clinical practice in the United States. Barriers to routine incorporation in practice should be identified and addressed. At the very least, providers should be aware that the presence of IM on gastric histology almost invariably implies the diagnosis of AG, and the presence of extensive atrophy and metaplasia are

associated with an increased cancer risk.<sup>40</sup> There should be a coordinated effort between gastroenterologists and pathologists to improve the consistency of documenting AG severity and extent, particularly if marked atrophy is present (BPA 2).

## **Diagnostic Workup**

#### Endoscopic Evaluation for Atrophic Gastritis

The endoscopic appearance of AG may be subtle. Endoscopists should perform a high-quality examination following a systematic approach in order to maximize diagnostic yield. First, endoscopists should ensure excellent mucosal visualization, which necessitates adequate air insufflation and mucosal cleansing, and should spend sufficient time carefully examining the gastric mucosa.<sup>41,42</sup> Defoaming and mucolytic agents, such as simethicone and 1 % N-acetylcysteine, may be considered because water irrigation alone may be insufficient for mucosal washing.<sup>43–45</sup> The entire gastric lumen should be examined for the overall appearance of the mucosa, including the color and texture, appearance of submucosal blood vessels, and the architecture of the gastric rugae, followed by targeted examinations of focal abnormalities using high-definition white-light endoscopy (HD-WLE) or image-enhanced techniques, such as narrow-band imaging (NBI). Photographic documentation should be obtained to cover the cardia and fundus, lesser and greater curvature of corpus and antrum, incisura angularis, and pylorus (Figure 2).

Providers should recognize that HpAG and AIG have different patterns of gastric mucosa involvement. In the former, the atrophy typically initiates in the gastric antrum and expands proximally, and may involve the entire stomach in severe cases. In 1969, Kimura and Takemoto proposed a classification system for AG based on the extent of the atrophic border.<sup>46</sup> In this system, gastric atrophy is categorized as closed (C) or open (O) type, each with a grade based on the extent of atrophic border (Supplementary Figure 2). Multiple reports have consistently demonstrated that severe or extensive atrophy (02-03 types) has significantly higher cumulative risk of gastric cancer compared with mild atrophy (C1-C2 types) $^{47-49}$ ; these findings are concordant with those based on OLGA/OLGIM systems described above. In AIG, because of the destruction of parietal cells by autoantibodies, the areas of atrophy primarily involve the gastric corpus and fundus with characteristic sparing of the antrum. In the early phase of the AIG, the mucosal changes are usually subtle except for nonspecific erythema, and the diagnosis of AIG can be missed without taking biopsies.<sup>17</sup> With progressive loss of parietal cells, the mucosa of the entire gastric body appears atrophic.

Compared to conventional WLE, HD-WLE offers significantly improved sensitivity for identifying premalignant mucosal changes (Figure 2).<sup>50-52</sup> Atrophic mucosa typically has a pale appearance, with increased visibility of submucosal blood vessels due to thinning of the gastric mucosa and loss of gastric folds (BPA 3). Frequently, a border of atrophic mucosa can be identified (Figure 2). In a Swedish

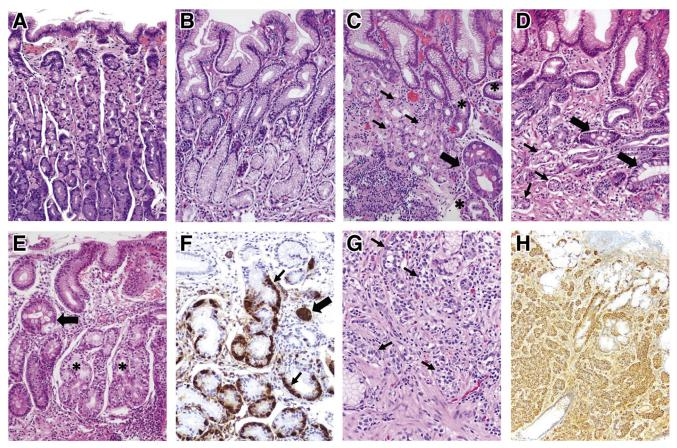

Figure 1. Histopathologic features of normal gastric mucosa, chronic AG, and gastric NET. (A) Normal gastric oxyntic mucosa, characterized by short foveolae (pits) and tightly packed, straight glands. The glands are primarily lined by parietal (pink) cells, which predominate in the upper two-thirds, and by chief (purple) cells at the base. (B) Normal antral mucosa, with wider foveolae and loosely packed glands, primarily lined by mucus-secreting cells. (C, D) H pylori-associated AG. (C) Corpus mucosa with chronic inflammation, moderate loss of oxyntic glands, pseudopyloric metaplasia (asterisks), and IM (thick arrow). Remaining parietal cells (thin arrows) are forming short, disorganized glands. In marked oxyntic atrophy (not shown), there may be complete absence of parietal and chief cells, making the histologic findings indistinguishable from those of antral atrophy. (D) Antral mucosa with shrunk, vanishing glands (thin arrows) and foci of IM (thick arrows) surrounded by fibromuscular tissue in the lamina propria. (E, F) Oxyntic mucosa showing fully developed autoimmune gastritis. (E) Complete absence of parietal and chief cells replaced by pseudopyloric (asterisks) and intestinal (arrow) metaplasia, in a background of chronic inflammation. In this case, glands with pseudopyloric metaplasia show ECL cell hyperplasia, highlighted in (F) with chromogranin A stain. Linear (thin arrows) and micronodular (thick arrow) ECL cell hyperplasia are observed. In earlier stages of autoimmune gastritis, the destruction of oxyntic glands by infiltrating lymphocytes (not shown) and the corpus-predominant pattern of inflammatory and atrophic changes strongly suggests this condition. (G, H) Gastric type 1 ECL cell NET. (G) The tumor is composed of well-differentiated cells with monomorphic round nuclei, arranged in small nests (arrows) infiltrating the lamina propria. The neuroendocrine differentiation is confirmed using chromogranin A stain (H).

study, the sensitivity and specificity of absence of rugal folds for moderate to severe AG in the gastric corpus were 67 % and 85 %, respectively.<sup>53</sup> A combination of magnifying endoscopy and chromoendoscopy or image-enhanced techniques (eg, NBI) provides more detailed evaluation of gastric mucosa and microvascular architecture. Although magnifying endoscopy is not routinely available in the United States, the near-focus function of the newergeneration HD endoscopes, which are available in the Unites States, does provide better differentiation of mucosal abnormalities compared to the older-generation HD-WLE<sup>54</sup> (Figure 2).

Because IM is an indicator of AG, providers should similarly be able to recognize endoscopic features of IM

(BPA 3). Compared to AG, IM can be more reliably identified using HD-WLE, with the sensitivity further improved with image-enhancing technology, such as NBI.<sup>52,55,56</sup> Relevant to US practice, prospective multicenter study using HD-WLE with NBI showed a sensitivity and specificity of 87% and 97% for the diagnosis of IM and 92% and 99% for the diagnosis of dysplasia, even without using magnifying endoscopy.<sup>57</sup> On HD-WLE, the areas with IM typically appear mildly nodular with ridged or tubulovillous mucosal patterns.<sup>52,57</sup> The "light blue crest" (LBC) sign, defined as fine, blue-white lines on the crests of the epithelial surface (Figure 2*G*), is characteristic for IM, with sensitivity and specificity approximately 90%, and positive and negative likelihood ratio 8.98 and 0.12, respectively, based on one

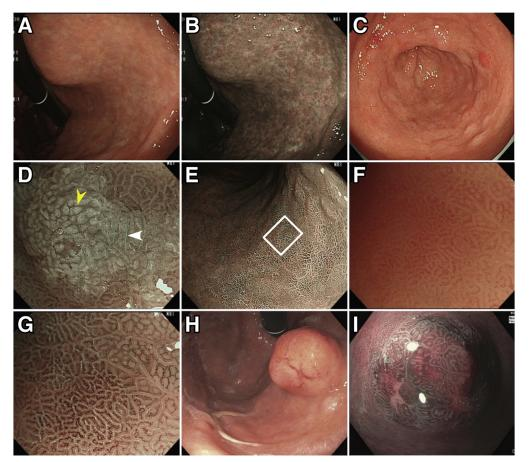

**Figure 2.** Typical endoscopic appearance of chronic AG, IM, and gastric NET. Characteristic endoscopic features of chronic AG include pale appearance of mucosa, loss of gastric rugal folds, and prominence of submucosal blood vessels due to thinning of the atrophied gastric epithelium, as shown in (*A*) HD-WLE and (*B*) NBI. Changes representing IM are frequently found in chronic AG (*C*–*G*). On HD-WLE, the areas with IM typically appear mildly nodular (*C*). On magnifying NBI (*D*), characteristic signs of IM include the LBC (*white arrowhead*) and white opaque field (WOF, *yellow arrowhead*) (or white opaque substance [WOS]). The LBC sign refers to the fine, blue-white lines on the crests of the epithelial surface, which correspond to histologic finding of the brush border (microvilli). The WOF (or WOS) is caused by light scattering at microscopic lipid droplets that accumulate in the mucosa of IM. Both LBC and WOF/WOS signs are best visualized using magnifying NBI. IM in the flat gastric mucosa is shown in (*E*) (nonmagnifying NBI image). (*F*, *G*) Magnified views of IM (*white square* [*E*]) with and without NBI, respectively, with abundant LBCs visible in (*G*). Note that areas of IM with LBC coexist with non-IM mucosa (*right upper corner* of [*G*]). (*H*) and (*l*) demonstrate endoscopic appearance of gastric NETs on HD-WLE (*H*) and near-focus NBI (*l*).

meta-analysis.<sup>58,59</sup> The so-called white opaque fields (or "white opaque substance") (Figure 2D), which is the result of microscopic lipid droplets that accumulate in the mucosa of gastric tumors and IM, is also a useful marker for IM, with high specificity (100%; 95% confidence interval, 85%–100%) and limited sensitivity (50%; 95% confidence interval, 40%–50%) in 1 study.<sup>60</sup>

#### **Biopsy Protocol**

In the United States, the diagnosis of AG requires histopathologic confirmation. Because of the higher risk in patients with extensive AG vs AG limited to the antrum, providers should follow the updated Sydney protocol for obtaining topographical biopsies.<sup>3</sup> This protocol has close to 100% sensitivity in identifying *H pylori* colonization as well.<sup>61</sup> The protocol requires 5 gastric biopsies, which should be placed in separately labeled jars<sup>3</sup>: 2 from the antrum along the lesser and greater curvature, within 2–3 cm of the pylorus; 2 from the gastric corpus (including 1 from the lesser curvature at 4 cm proximal to the incisura angularis and the other from the middle portion of the greater curvature of the gastric body at 8 cm from the cardia), and 1 from the incisura angularis. Because AG/IM frequently involves the incisura angularis, providers should not skip this site when obtaining biopsies.<sup>62–64</sup> If the cost incurred by separating each of these sites is a concern, at a minimum the biopsies should be placed in 2 separate specimen jars labeled antrum/incisura and body. Targeted biopsies should be obtained from any visible mucosal abnormalities and placed in appropriately labeled specimen jars (BPA 4).

#### Serologic Diagnosis

Serum pepsinogens (PGs) reflect both the functional and morphologic status of the gastric mucosa and are useful markers of extensive atrophy.<sup>65</sup> Chief and mucous neck cells

in the gastric corpus and fundic glands secrete both PG I and PG II, while PG II (but not PG I) is also produced by pyloric glands and Brunner's glands. At least in regions with high gastric cancer incidence (with most studies from East Asia), PG I levels (<70  $\mu$ g/L) and low PG I:II ratio (<3.0) demonstrate a high sensitivity and specificity for severe corpus atrophy.<sup>66</sup> However, PG testing is not available for routine clinical use in the United States.

In patients with histology compatible with AIG, providers should check parietal cell antibodies (PCAs) and intrinsic factor antibodies (IFA) to assist with the diagnosis (BPA 5). PCA is the most sensitive serum biomarker for AIG, but false positives are not uncommon, as PCA can be elevated in *H pylori* infection and other autoimmune diseases.<sup>19,67</sup> IFA has low sensitivity (<30% in many studies) but high specificity, and is more often positive later in the disease course.<sup>32,68</sup> Autoantibody positivity might also predate clinical presentation of AIG, particularly in individuals with other autoimmune disorders.<sup>19,69</sup>

#### Management

#### Test and Treat for Helicobactor pylori

The vast majority of patients with AG have evidence of current or prior infection of *H pylori*.<sup>70,71</sup> Irrespective of etiology, patients with AG should be tested for H pylori and, if positive, *H pylori* should be eradicated. Subsequent nonserologic H pylori testing should be performed to confirm successful eradication (BPA 6). Normal gastric mucosa may be restored over time in some patients with AG after successful H pylori eradication,<sup>72</sup> although most patients may have passed a "point-of-no-return" in which the gastric mucosal damage cannot be reversed despite H pylori eradication.<sup>73</sup> For these patients, their risk remains elevated, particularly among those with extensive or moderate to severe atrophy (eg, OLGA/OLGIM III/IV), providing the clinical rationale for endoscopic surveillance even after successful H pylori eradication, a practice supported by international guidelines (Supplementary Table 1). Nevertheless, despite persistent signs of AG, H pylori eradication does still appear to reduce the risk of gastric cancer.<sup>74</sup>

## Endoscopic Surveillance of Atrophic Gastritis

Overall, only a small minority of patients with AG will have neoplastic complications. There is a lack of prospective, randomized controlled trials to support the benefits of performing routine surveillance endoscopy for patients with AG, namely reduced gastric cancerrelated morbidity and mortality. However, multiple observational studies consistently demonstrate a strong association between severe AG (based on histology, anatomic distribution, or OLGA/OLGIM III/IV stages) and increased risk of gastric adenocarcinoma; this provides the justification for endoscopic surveillance for these patients to increase the likelihood of detection of gastric cancer at an early stage when resection with

curative intent is possible.<sup>37,75-79</sup> In addition to risk stratification for gastric neoplasia, endoscopic surveillance in patients with AG should also consider comorbidities, as well as patient values and priorities.<sup>80,81</sup> Providers should consider performing endoscopic surveillance every 3 years in patients with advanced AG. However, it should be recognized that optimal surveillance intervals remain to be determined, and shorter or longer intervals may be appropriate depending on individual risk assessment (BPA 7). An algorithm for clinical management of AG is shown in Figure 3.

Additional risk factors that should be considered for informing surveillance intervals include the quality of baseline endoscopy, family history of gastric cancer, immigration history from geographic regions with high incidence of gastric cancer, persistent *H pylori* infection, smoking history and dietary factors, among others.<sup>80,82</sup> This risk stratification-based approach is overall consistent with current guidelines from different professional societies on surveillance for chronic AG and GIM (Supplementary Table 1).

The optimal surveillance strategy for individuals with AIG is unclear (BPA 8). The current European Society for Gastrointestinal Endoscopy guidelines advocate performing surveillance endoscopy at 3–5 years in patients with AIG.<sup>38</sup> In patients with PA, observational studies suggest that the risk of gastric adenocarcinoma might be highest within the first year of diagnosis. Reflective of this, the American Society of Gastrointestinal Endoscopy advocates that an upper endoscopy be performed within 6 months of the diagnosis of PA.<sup>83</sup> The development of upper gastrointestinal symptoms in patients with PA should also prompt diagnostic endoscopy (BPA 9).

## Management of Gastric Neuroendocrine Tumors

Gastric NETs associated with AG represent approximately 80%-90% of all gastric NETs and are overwhelmingly categorized as type 1.84 Small NETs are typically asymptomatic and often diagnosed incidentally. These usually appear as small to tiny nodules <10 mm and are most often found at the gastric corpus or fundus; they are typically well-differentiated with an indolent course.<sup>85-88</sup> Endoscopically, they present as polypoid lesions in slight yellow or red color on HD-WLE (Figure 2H-I). The prognosis is determined by the size, depth of invasion, and mitotic activity of the tumor. The rate of metastasis is <10% in gastric NETs  $\leq 2$  cm but approaches 20 % in NETs >2 cm.<sup>89</sup> Small gastric NETs <1 cm are generally amenable to endoscopic resection. The optimal interval for endoscopic surveillance has not been well defined. Providers should resect all small NETs <1 cm endoscopically, and should consider surveillance endoscopy every 1-2 years, depending on the burden of NETs (BPA 10). For gastric NETs >1-2cm, providers should consider endoscopic ultrasound to assess depth of tumor invasion and presence of local metastasis to help guide further management.<sup>90</sup> Surgical resection is appropriate for NETs >2 cm, with invasion past the submucosa, or with evidence of lymph node metastasis.<sup>89,90</sup>

Endoscopic	Non-endoscopic
Obtain topographical biopsies to determine anatomic extent and histologic severity for risk stratification	• Test for <i>H pylori</i> , treat if positive and confirm eradication
	Evaluate for anemia
<ul> <li>Surveillance endoscopy should be considered in patients with*         <ul> <li>Advanced AG: every 3 years</li> <li>AIG: interval based on individualized assessment</li> </ul> </li> </ul>	• Evaluate for micronutrient deficiencies, such as iron and vitamin B12 (irrespective of anemia)
(see text)	In patients with AIG
<ul> <li>In patients with newly diagnosed PA, upper endoscopy should be considered for risk stratification and to evaluate for prevalent gastric neoplasia and NETs</li> </ul>	<ul> <li>Screen for autoimmune thyroid disease</li> <li>Low threshold to evaluate other autoimmune diseases based on clinical presentation (e.g. type I diabetes)</li> </ul>
	Check PCA and IFA in patients with endoscopic/
Evaluate for NETs and manage accordingly (see text)	histologic findings consistent with AIG**

\*For AIG and advanced AG, surveillance should be based on shared decision-making and individual risk assessment. Advanced AG is defined based on 1) anatomic extent and 2) histological grade.

\*\*Endoscopic findings include corpus-predominant pattern with antral sparing; histological findings include oxyntic mucosa atrophy with lymphoplasmacytic infiltrate.

Figure 3. Algorithm for clinical management of AG.

## Management of Coexisting Conditions Associated With Atrophic Gastritis

Patients with corpus-predominant AG, irrespective of etiology, are at an increased risk of developing iron and vitamin B-12 deficiency due to reduced gastric acid secretion and intrinsic factor. Iron deficiency is common, with some series reporting this in up to 50% of patients with corpus-predominant AG, and often presents much earlier than the manifestation of B-12 deficiency.<sup>19</sup> Providers should therefore evaluate for iron and vitamin B-12 deficiency in patients with AG, especially if corpus-predominant; likewise, in patients with unexplained iron or vitamin B-12 deficiency, AG should be considered in the differential diagnosis and appropriate diagnostic evaluation pursued (BPA 11).

Providers should recognize that there is an established association between AIG and other autoimmune diseases, especially autoimmune thyroid disease, perhaps related to shared genetic susceptibility loci.<sup>91–93</sup> Screening for autoimmune thyroid disease should be considered in patients diagnosed with AIG. Providers should also have a low threshold to evaluate for other associated autoimmune diseases, including type 1 diabetes mellitus and Addison's disease, if the clinical picture is consistent<sup>94</sup> (BPA 12).

## Conclusions

Providers should recognize AG as an important, albeit frequently underdiagnosed, condition with both gastric and extragastric manifestations. Patients with severe AG should be considered for endoscopic surveillance for the purpose of early gastric cancer detection and may require additional management considerations, including attention to micronutrient deficiencies, particularly iron and vitamin B-12 deficiencies. Coordinated efforts between gastroenterologists and pathologists are needed to improve the diagnosis and characterization of AG. In addition, collaborative efforts are also needed, particularly in the form of comparative clinical trials in US populations, in order to refine risk stratification algorithms and optimize surveillance strategies for patients with AG.

## **Supplementary Material**

Note: The first 25 references associated with this article are available below in print. The remaining references accompanying this article are available online only with the electronic version of the article. To access the supplementary material accompanying this article, visit the online version of *Gastroenterology* at www.gastrojournal.org, and at https://doi.org/10.1053/j.gastro.2021.06.078.

### References

- Rugge M, Correa P, Dixon MF, et al. Gastric mucosal atrophy: interobserver consistency using new criteria for classification and grading. Aliment Pharmacol Ther 2002; 16:1249–1259.
- Sugano K, Tack J, Kuipers EJ, et al. Kyoto global consensus report on *Helicobacter pylori* gastritis. Gut 2015;64:1353–1367.
- 3. Dixon MF, Genta RM, Yardley JH, et al. Classification and grading of gastritis. The updated Sydney System. International Workshop on the Histopathology of Gastritis, Houston 1994. Am J Surg Pathol 1996; 20:1161–1181.
- 4. Correa P, Haenszel W, Cuello C, et al. A model for gastric cancer epidemiology. Lancet 1975;2:58–60.

- Lahner E, Zagari RM, Zullo A, et al. Chronic atrophic gastritis: natural history, diagnosis and therapeutic management. A position paper by the Italian Society of Hospital Gastroenterologists and Digestive Endoscopists [AIGO], the Italian Society of Digestive Endoscopy [SIED], the Italian Society of Gastroenterology [SIGE], and the Italian Society of Internal Medicine [SIMI]. Dig Liver Dis 2019;51:1621–1632.
- Namekata T, Miki K, Kimmey M, et al. Chronic atrophic gastritis and *Helicobacter pylori* infection among Japanese Americans in Seattle. Am J Epidemiol 2000;151:820– 830.
- Song H, Held M, Sandin S, et al. Increase in the prevalence of atrophic gastritis among adults age 35 to 44 years old in northern Sweden between 1990 and 2009. Clin Gastroenterol Hepatol 2015;13:1592–1600.e1.
- Weck MN, Brenner H. Prevalence of chronic atrophic gastritis in different parts of the world. Cancer Epidemiol Biomarkers Prev 2006;15:1083–1094.
- 9. Choi CE, Sonnenberg A, Turner K, et al. High prevalence of gastric preneoplastic lesions in east asians and hispanics in the USA. Dig Dis Sci 2015;60:2070–2076.
- Adamu MA, Weck MN, Gao L, et al. Incidence of chronic atrophic gastritis: systematic review and meta-analysis of follow-up studies. Eur J Epidemiol 2010;25:439–448.
- Altayar O, Davitkov P, Shah SC, et al. AGA technical review on gastric intestinal metaplasia-epidemiology and risk factors. Gastroenterology 2020;158:732–744.e16.
- Nguyen T, Ramsey D, Graham D, et al. The prevalence of Helicobacter pylori remains high in African American and Hispanic veterans. Helicobacter 2015;20:305–315.
- **13.** Annibale B, Esposito G, Lahner E. A current clinical overview of atrophic gastritis. Expert Rev Gastroenterol Hepatol 2020;14:93–102.
- Correa P, Piazuelo MB, Wilson KT. Pathology of gastric intestinal metaplasia: clinical implications. Am J Gastroenterol 2010;105:493–498.
- Song JH, Kim YS, Heo NJ, et al. High salt intake is associated with atrophic gastritis with intestinal metaplasia. Cancer Epidemiol Biomarkers Prev 2017;26:1133–1138.
- Notsu T, Adachi K, Mishiro T, et al. Prevalence of autoimmune gastritis in individuals undergoing medical checkups in Japan. Intern Med 2019;58:1817–1823.
- Park JY, Cornish TC, Lam-Himlin D, et al. Gastric lesions in patients with autoimmune metaplastic atrophic gastritis (AMAG) in a tertiary care setting. Am J Surg Pathol 2010;34:1591–1598.
- Kuipers EJ. Pernicious anemia, atrophic gastritis, and the risk of cancer. Clin Gastroenterol Hepatol 2015;13:2290– 2292.
- 19. Lenti MV, Rugge M, Lahner E, et al. Autoimmune gastritis. Nat Rev Dis Primers 2020;6:56.

- 20. Centanni M, Marignani M, Gargano L, et al. Atrophic body gastritis in patients with autoimmune thyroid disease: an underdiagnosed association. Arch Intern Med 1999;159:1726–1730.
- 21. Jacobson DL, Gange SJ, Rose NR, et al. Epidemiology and estimated population burden of selected autoimmune diseases in the United States. Clin Immunol Immunopathol 1997;84:223–243.
- 22. Vannella L, Lahner E, Osborn J, et al. Risk factors for progression to gastric neoplastic lesions in patients with atrophic gastritis. Aliment Pharmacol Ther 2010; 31:1042–1050.
- 23. Dinis-Ribeiro M, Lopes C, da Costa-Pereira A, et al. A follow up model for patients with atrophic chronic gastritis and intestinal metaplasia. J Clin Pathol 2004; 57:177–182.
- 24. Nieuwenburg SAV, Mommersteeg MC, Eikenboom EL, et al. Factors associated with the progression of gastric intestinal metaplasia: a multicenter, prospective cohort study. Endosc Int Open 2021;9:E297–E305.
- 25. Vannella L, Lahner E, Osborn J, et al. Systematic review: gastric cancer incidence in pernicious anaemia. Aliment Pharmacol Ther 2013;37:375–382.

#### Author names in bold designate shared co-first authorship.

Received May 5, 2021. Accepted June 28, 2021.

#### Correspondence

Address correspondence to: Shailja C. Shah, MD, MPH, Veterans Affairs San Diego Healthcare System, 3350 La Jolla Village Drive, 3-South (Gl Section), San Diego, California 92161. e-mail: s6shah@health.ucsd.edu.

#### Acknowledgments

This Expert Review was commissioned and approved by the American Gastroenterological Association (AGA) Institute Clinical Practice Updates Committee and the AGA Governing Board to provide timely guidance on a topic of high clinical importance to the AGA membership, and underwent internal peer review by the Clinical Practice Update Committee and external peer review through standard procedures of *Gastroenterology*.

The authors would like to sincerely thank Dr Noriya Uedo (Department of Gastrointestinal Oncology, Osaka International Cancer Institute, Japan), Dr Arnoldo Riquelme (Pontificia Universidad Católica de Chile, Chile), Dr Alberto Espino (Pontificia Universidad Católica de Chile, Chile), and Dr Kay Washington (Vanderbilt University Medical Center, Nashville, TN) for providing endoscopic and histologic images used in this manuscript, as well as for their kind correspondence.

#### Conflicts of interest

This author disclosed the following: Shailja C. Shah serves as a consultant for Phathom Pharmaceuticals. The remaining authors disclose no conflicts.

#### Funding

Shailja Č. Shah is supported by an American Gastroenterological Association Research Scholar Award (2019) and a Veterans Affairs Career Development Award ICX002027A01. Dan Li is supported by a Delivery Science Grant and the Physician Researcher Program of the Kaiser Permanente Northern California Division of Research. M. Blanca Piazuelo is supported by US National Institutes of Health grants P01CA028842, R01CA190612, P01CA116087, R21Al142042, R01DK058587, 5P30 DK058404, and Department of Defense grant W81XWH-18-1-0301.

## **Additional References**

- 26. Vannella L, Sbrozzi-Vanni A, Lahner E, et al. Development of type I gastric carcinoid in patients with chronic atrophic gastritis. Aliment Pharmacol Ther 2011; 33:1361–1369.
- 27. Delle Fave G, Kwekkeboom DJ, Van Cutsem E, et al. ENETS Consensus Guidelines for the management of patients with gastroduodenal neoplasms. Neuroendocrinology 2012;95:74–87.
- 28. Lahner E, Esposito G, Pilozzi E, et al. Occurrence of gastric cancer and carcinoids in atrophic gastritis during prospective long-term follow up. Scand J Gastroenterol 2015;50:856–865.
- 29. Modlin IM, Lye KD, Kidd M. A 50-year analysis of 562 gastric carcinoids: small tumor or larger problem? Am J Gastroenterol 2004;99:23–32.
- Song H, Zhu J, Lu D. Long-term proton pump inhibitor (PPI) use and the development of gastric pre-malignant lesions. Cochrane Database Syst Rev 2014:CD010623.
- **31.** Ellis L, Shale MJ, Coleman MP. Carcinoid tumors of the gastrointestinal tract: trends in incidence in England since 1971. Am J Gastroenterol 2010;105:2563–2569.
- 32. Kulnigg-Dabsch S. Autoimmune gastritis. Wien Med Wochenschr 2016;166:424–430.
- **33.** Pittman ME, Voltaggio L, Bhaijee F, et al. Autoimmune metaplastic atrophic gastritis: recognizing precursor lesions for appropriate patient evaluation. Am J Surg Pathol 2015;39:1611–1620.
- 34. Hall SN, Appelman HD. Autoimmune gastritis. Arch Pathol Lab Med 2019;143:1327–1331.
- **35.** Sato Y, Iwafuchi M, Ueki J-I, et al. Gastric carcinoid tumors without autoimmune gastritis in Japan: a relationship with Helicobacter pylori infection. Dig Dis Sci 2002;47:579–585.
- **36.** Rugge M, Meggio A, Pennelli G, et al. Gastritis staging in clinical practice: the OLGA staging system. Gut 2007;56:631–636.
- **37.** Capelle LG, de Vries AC, Haringsma J, et al. The staging of gastritis with the OLGA system by using intestinal metaplasia as an accurate alternative for atrophic gastritis. Gastrointest Endosc 2010;71:1150–1158.
- 38. Pimentel-Nunes P, Libânio D, Marcos-Pinto R, et al. Management of epithelial precancerous conditions and lesions in the stomach (MAPS II): European Society of Gastrointestinal Endoscopy (ESGE), European Helicobacter and Microbiota Study Group (EHMSG), European Society of Pathology (ESP), and Sociedade Portuguesa de Endoscopia Digestiva (SPED) guideline update 2019. Endoscopy 2019;51:365–388.
- **39.** Banks M, Graham D, Jansen M, et al. British Society of Gastroenterology guidelines on the diagnosis and management of patients at risk of gastric adenocarcinoma. Gut 2019;68:1545–1575.
- 40. **Gawron AJ, Shah SC**, Altayar O, et al. AGA technical review on gastric intestinal metaplasia-natural history and clinical outcomes. Gastroenterology 2020; 158:705–731.e5.
- 41. Park JM, Huo SM, Lee HH, et al. Longer observation time increases proportion of neoplasms detected by

esophagogastroduodenoscopy. Gastroenterology 2017;153:460–469.e1.

- 42. Teh JL, Tan JR, Lau LJF, et al. Longer examination time improves detection of gastric cancer during diagnostic upper gastrointestinal endoscopy. Clin Gastroenterol Hepatol 2015;13:480–487.e2.
- **43.** Burke E, Harkins P, Moriarty F, Ahmed I. Does premedication with mucolytic agents improve mucosal visualization during oesophagogastroduodenoscopy: a systematic review and meta-analysis. Surg Res Pract 2021;2021:1570121.
- 44. Monrroy H, Vargas JI, Glasinovic E, et al. Use of Nacetylcysteine plus simethicone to improve mucosal visibility during upper GI endoscopy: a double-blind, randomized controlled trial. Gastrointest Endosc 2018;87:986–993.
- **45.** Neale JR, James S, Callaghan J, Patel P. Premedication with N-acetylcysteine and simethicone improves mucosal visualization during gastroscopy: a randomized, controlled, endoscopist-blinded study. Eur J Gastroenterol Hepatol 2013;25:778–783.
- **46.** Kimura K, Takemoto T. An endoscopic recognition of the atrophic border and its significance in chronic gastritis. Endoscopy 1969;3:87–97.
- 47. Masuyama H, Yoshitake N, Sasai T, et al. Relationship between the degree of endoscopic atrophy of the gastric mucosa and carcinogenic risk. Digestion 2015; 91:30–36.
- **48.** Shichijo S, Hirata Y, Niikura R, et al. Histologic intestinal metaplasia and endoscopic atrophy are predictors of gastric cancer development after *Helicobacter pylori* eradication. Gastrointest Endosc 2016;84:618–624.
- **49.** Toyoshima O, Yamaji Y, Yoshida S, et al. Endoscopic gastric atrophy is strongly associated with gastric cancer development after *Helicobacter pylori* eradication. Surg Endosc 2017;31:2140–2148.
- **50.** Ang TL, Pittayanon R, Lau JYW, et al. A multicenter randomized comparison between high-definition white light endoscopy and narrow band imaging for detection of gastric lesions. Eur J Gastroenterol Hepatol 2015; 27:1473–1478.
- **51.** Panteris V, Nikolopoulou S, Lountou A, et al. Diagnostic capabilities of high-definition white light endoscopy for the diagnosis of gastric intestinal metaplasia and correlation with histologic and clinical data. Eur J Gastroenterol Hepatol 2014;26:594–601.
- 52. Pimentel-Nunes P, Libânio D, Lage J, et al. A multicenter prospective study of the real-time use of narrow-band imaging in the diagnosis of premalignant gastric conditions and lesions. Endoscopy 2016; 48:723–730.
- **53.** Redéen S, Petersson F, Jönsson KA, et al. Relationship of gastroscopic features to histological findings in gastritis and *Helicobacter pylori* infection in a general population sample. Endoscopy 2003;35:946–950.
- 54. Anagnostopoulos GK, Yao K, Kaye P, et al. High-resolution magnification endoscopy can reliably identify normal gastric mucosa, Helicobacter pylori-associated gastritis, and gastric atrophy. Endoscopy 2007;39:202– 207.

- 55. Buxbaum JL, Hormozdi D, Dinis-Ribeiro M, et al. Narrow-band imaging versus white light versus mapping biopsy for gastric intestinal metaplasia: a prospective blinded trial. Gastrointest Endosc 2017;86:857–865.
- Rodríguez-Carrasco M, Esposito G, Libânio D, et al. Image-enhanced endoscopy for gastric preneoplastic conditions and neoplastic lesions: a systematic review and meta-analysis. Endoscopy 2020;52:1048–1065.
- **57.** Pimentel-Nunes P, Dinis-Ribeiro M, Soares JB, et al. A multicenter validation of an endoscopic classification with narrow band imaging for gastric precancerous and cancerous lesions. Endoscopy 2012;44:236–246.
- 58. Wang L, Huang W, Du J, et al. Diagnostic yield of the light blue crest sign in gastric intestinal metaplasia: a meta-analysis. PLoS One 2014;9:e92874.
- **59.** Uedo N, Ishihara R, Iishi H, et al. A new method of diagnosing gastric intestinal metaplasia: narrow-band imaging with magnifying endoscopy. Endoscopy 2006;38:819–824.
- 60. Kanemitsu T, Yao K, Nagahama T, et al. Extending magnifying NBI diagnosis of intestinal metaplasia in the stomach: the white opaque substance marker. Endoscopy 2017;49:529–535.
- 61. El-Zimaity HM, Graham DY. Evaluation of gastric mucosal biopsy site and number for identification of Helicobacter pylori or intestinal metaplasia: role of the Sydney System. Hum Pathol 1999;30:72–77.
- 62. Varbanova M, Wex T, Jechorek D, et al. Impact of the angulus biopsy for the detection of gastric preneoplastic conditions and gastric cancer risk assessment. J Clin Pathol 2016;69:19–25.
- **63.** Isajevs S, Liepniece-Karele I, Janciauskas D, et al. The effect of incisura angularis biopsy sampling on the assessment of gastritis stage. Eur J Gastroenterol Hepatol 2014;26:510–513.
- 64. Kim Y-I, Kook M-C, Cho S-J, et al. Effect of biopsy site on detection of gastric cancer high-risk groups by OLGA and OLGIM stages. Helicobacter 2017;22(6): e12442.
- Samloff IM, Varis K, Ihamaki T, et al. Relationships among serum pepsinogen I, serum pepsinogen II, and gastric mucosal histology. A study in relatives of patients with pernicious anemia. Gastroenterology 1982; 83:204–209.
- 66. Lorente S, Doiz O, Trinidad Serrano M, et al. *Helicobacter pylori* stimulates pepsinogen secretion from isolated human peptic cells. Gut 2002;50:13–18.
- 67. Annibale B, Marignani M, Azzoni C, et al. Atrophic body gastritis: distinct features associated with *Helicobacter pylori* infection. Helicobacter 1997;2:57–64.
- **68.** Lahner E, Norman GL, Severi C, et al. Reassessment of intrinsic factor and parietal cell autoantibodies in atrophic gastritis with respect to cobalamin deficiency. Am J Gastroenterol 2009;104:2071–2079.
- 69. Tozzoli R, Kodermaz G, Perosa AR, et al. Autoantibodies to parietal cells as predictors of atrophic body gastritis: a five-year prospective study in patients with autoimmune thyroid diseases. Autoimmun Rev 2010; 10:80–83.

- **70.** Annibale B, Negrini R, Caruana P, et al. Two-thirds of atrophic body gastritis patients have evidence of *Helicobacter pylori* infection. Helicobacter 2001;6:225–233.
- 71. Annibale B, Lahner E, Santucci A, et al. CagA and VacA are immunoblot markers of past *Helicobacter pylori* infection in atrophic body gastritis. Helicobacter 2007; 12:23–30.
- 72. Vannella L, Lahner E, Bordi C, et al. Reversal of atrophic body gastritis after *H. pylori* eradication at long-term follow-up. Dig Liver Dis 2011;43. 295–259.
- **73.** Piazuelo MB, Bravo LE, Mera RM, et al. The Colombian chemoprevention trial: 20-year follow-up of a cohort of patients with gastric precancerous lesions. Gastroenterology 2021;160:1106–1117.e3.
- Kato M, Hayashi Y, Nishida T, et al. Helicobacter pylori eradication prevents secondary gastric cancer in patients with mild-to-moderate atrophic gastritis [published online ahead of print January 5, 2021]. J Gastroenterol Hepatol https://doi.org/10.1111/jgh.15396
- **75.** Yue H, Shan L, Bin L. The significance of OLGA and OLGIM staging systems in the risk assessment of gastric cancer: a systematic review and meta-analysis. Gastric Cancer 2018;21:579–587.
- **76.** Rugge M, de Boni M, Pennelli G, et al. Gastritis OLGAstaging and gastric cancer risk: a twelve-year clinicopathological follow-up study. Aliment Pharmacol Ther 2010;31:1104–1111.
- 77. Leung WK, Ho HJ, Lin J-T, et al. Prior gastroscopy and mortality in patients with gastric cancer: a matched retrospective cohort study. Gastrointest Endosc 2018; 87:119–127.e3.
- **78.** Gong EJ, Ahn JY, Jung H-Y, et al. Risk factors and clinical outcomes of gastric cancer identified by screening endoscopy: a case-control study. J Gastroenterol Hepatol 2014;29:301–309.
- **79.** Jun JK, Choi KS, Lee H-Y, et al. Effectiveness of the korean national cancer screening program in reducing gastric cancer mortality. Gastroenterology 2017; 152:1319–1328.e7.
- **80.** Gupta S, Li D, El Serag HB, et al. AGA clinical practice guidelines on management of gastric intestinal metaplasia. Gastroenterology 2020;158:693–702.
- 81. Esposito G, Dilaghi E, Cazzato M, et al. Endoscopic surveillance at 3 years after diagnosis, according to European guidelines, seems safe in patients with atrophic gastritis in a low-risk region. Dig Liver Dis 2021;53:467–473.
- 82. Nam JH, Choi IJ, Cho S-J, et al. Association of the interval between endoscopies with gastric cancer stage at diagnosis in a region of high prevalence. Cancer 2012;118:4953–4960.
- **83.** ASGE Standards of Practice Committee, Evans JA, Chandrasekhara V, et al. The role of endoscopy in the management of premalignant and malignant conditions of the stomach. Gastrointest Endosc 2015;82:1–8.
- La Rosa S, Rindi G, Solcia E, et al. Gastric neuroendocrine neoplasms, WHO Classification of Tumours. 5th edn. IARC Press, 2019:104–109.

#### October 2021

- **85.** Gladdy RA, Strong VE, Coit D, et al. Defining surgical indications for type I gastric carcinoid tumor. Ann Surg Oncol 2009;16:3154–3160.
- **86.** Uygun A, Kadayifci A, Polat Z, et al. Long-term results of endoscopic resection for type I gastric neuroendocrine tumors. J Surg Oncol 2014;109:71–74.
- 87. Merola E, Sbrozzi-Vanni A, Panzuto F, et al. Type I gastric carcinoids: a prospective study on endoscopic management and recurrence rate. Neuroendocrinology 2012;95:207–213.
- Borch K, Ahrén B, Ahlman H, et al. Gastric carcinoids: biologic behavior and prognosis after differentiated treatment in relation to type. Ann Surg 2005;242:64–73.
- **89.** Saund MS, Al Natour RH, Sharma AM, et al. Tumor size and depth predict rate of lymph node metastasis and utilization of lymph node sampling in surgically managed gastric carcinoids. Ann Surg Oncol 2011;18:2826–2832.
- **90.** Shah MH, Goldner WS, Halfdanarson TR, et al. NCCN guidelines insights: neuroendocrine and adrenal tumors, version 2.2018. J Natl Compr Canc Netw 2018; 16:693–702.

- **91.** Varis K, Ihamäki T, Härkönen M, et al. Gastric morphology, function, and immunology in first-degree relatives of probands with pernicious anemia and controls. Scand J Gastroenterol 1979;14:129–139.
- **92.** Silveira PA, Wilson WE, Esteban LM, et al. Identification of the Gasa3 and Gasa4 autoimmune gastritis susceptibility genes using congenic mice and partitioned, segregative and interaction analyses. Immunogenetics 2001;53:741–750.
- **93.** Magris R, De Re V, Maiero S, et al. Low pepsinogen I/II ratio and high gastrin-17 levels typify chronic atrophic autoimmune gastritis patients with gastric neuroendocrine tumors. Clin Transl Gastroenterol 2020;11: e00238.
- 94. Minalyan A, Benhammou JN, Artashesyan A, et al. Autoimmune atrophic gastritis: current perspectives. Clin Exp Gastroenterol 2017;10:19–27.

Author names in bold designate shared co-first authorship.

		Corpus			
	Atrophy Score	No Atrophy (score 0)	Mild Atrophy (score 1)	Moderate Atrophy (score 2)	Severe Atroph (score 3)
A n t	No Atrophy (score 0) (including incisura angularis)	STAGE 0	STAGE I	STAGE II	STAGE II
	Mild Atrophy (score 1) (including incisura angularis)	STAGE I	STAGE I	STAGE II	STAGE III
r u	Moderate Atrophy (score 2) (including incisura angularis)	STAGE II	STAGE II	STAGE III	STAGE IV
m	Severe Atrophy (score 3) (including incisura angularis)	STAGE III	STAGE III	STAGE IV	STAGE IV

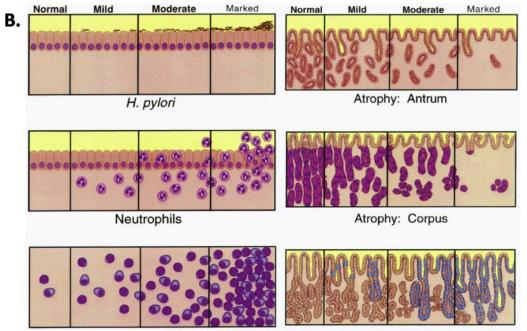

Mononuclear Cells

Intestinal Metaplasia

**Supplementary Figure 1.** OLGA classification system for risk assessment in AG, which incorporates anatomic extent and histologic grade (A). The OLGA stage is determined by the combination of the histopathologic severity (score 0–3) of atrophic changes in each anatomic compartment (antrum/incisura and corpus). The OLGIM (not pictured) has similar prognostic value for gastric neoplasia as OLGA, with the distinct advantage of improved reproducibility and interobserver agreement, but with the disadvantage of downstaging some high-risk individuals. Stages III and IV in both OLGA and OLGIM systems are associated with a significantly higher risk of gastric cancer compared to stages 0–II. Of note, the Kimura-Takemoto classification (Supplementary Figure 2D, below) demonstrates good correlation with the OLGA system in terms of its value in risk stratification. From Rugge et al,<sup>36</sup> reprinted with permission from Elsevier. (*B*) Visual analogue scale of the Updated Sydney System for histopathologic severity grading of atrophic changes (*right panels*). From Dixon et al,<sup>3</sup> reprinted with permission from Wolters Kluwer Health.

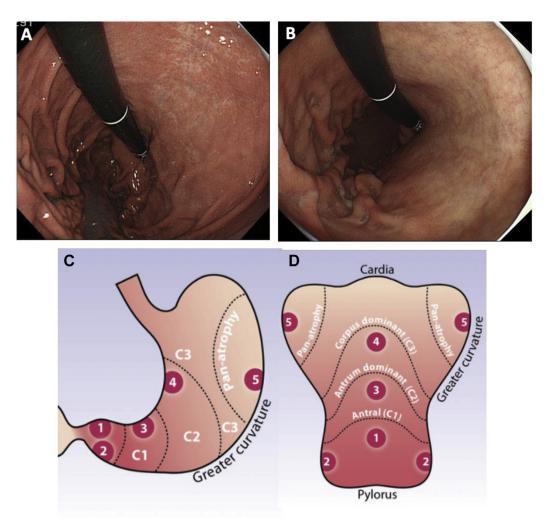

**Supplementary Figure 2.** Endoscopic appearance of AG. The characteristic endoscopic features of AG include paleappearing gastric mucosa, loss of rugal folds, increased visibility of submucosal blood vessels due to the thinning of gastric mucosa, and frequently, presence of a visible atrophic border (*A*, *B*). (*C*, *D*) Illustrations of the updated Sydney and modified Kimura-Takemoto classification systems for histopathologic and endoscopic staging, respectively, of chronic AG. The numbers in (*C*) correspond to the topographical locations where biopsies should be obtained: lesser (1) and greater (2) curvatures of the antrum within 2–3 cm of the pylorus; the incisura (3); and lesser (4) and greater (5) curvatures of the corpus. (*D*) Stomach opened in the coronal view. The Kimura-Takemoto classification categorizes AG as closed (C) or open (O) type, based on the extent of the atrophic border. Closed-type 1 (C-1) atrophy is limited to the antrum, C-2 atrophy is limited to the antrum and lesser curvature of the distal gastric body, and C-3 includes the antrum and lesser curvature of the proximal gastric body, while the atrophic border in open-type (O-1 to O-3) further spreads from the anterior wall (O-1) to the greater curvature (O-3). Multiple reports have shown a strong correlation between the extensive atrophy (O types) and higher risk of gastric cancer compared to limited atrophy (C1-C2 types). The endoscopic image A represents C-2 type with the atrophic border on the lesser curvature between the incisura angularis and cardia, while endoscopic image B represents O-2 type because the atrophic border exists beyond the cardia and in the middle of anterior and posterior walls. (*C*, *D*) From Banks et al, reproduced with permission.<sup>39</sup>

## Supplementary Table 1. Summary of Clinical Guidance From International Professional Societies on Endoscopic Surveillance for Atrophic Gastritis

Professional society	Recommendations
American Gastroenterological Association (AGA), 2020 <sup>80</sup>	<ol> <li>In patients with GIM, the AGA suggests against routine use of endoscopic surveillance (quality of evidence: very low; grade of recommendation: conditional)</li> <li><i>Comments</i>: Patients with GIM at higher risk for gastric cancer who put a high value on potential but uncertain reduction in gastric cancer mortality, and who put a low value on potential risks of surveillance endoscopies, may reasonably elect for surveillance. Patients with GIM specifically at higher risk of gastric cancer include those with: 1) incomplete vs complete GIM; 2) extensive vs limited GIM; and 3) family history of gastric cancer. Patients at overall increased risk for gastric cancer include: 1) racial and ethnic minorities and 2) immigrants from high-incidence regions.</li> <li>In patients with GIM, the AGA suggests against routine repeat short-interval endoscopy with biopsies for the purpose of risk stratification (quality of evidence: very low; grade of recommendation: conditional)</li> <li><i>Comments</i>: Based on shared decision-making, patients with GIM and high-risk stigmata, concerns about completeness of baseline endoscopy, and/or who are at overall increased risk for gastric cancer (ie, racial and ethnic minorities, immigrants from regions with high gastric cancer incidence, or individuals with family history of first-degree relative with gastric cancer) may reasonably elect for repeat endoscopy within 1 y for risk stratification.</li> </ol>
European Society of Gastrointestinal Endoscopy (ESGE), 2019 <sup>38</sup>	<ol> <li>For patients with mild to moderate atrophy restricted to the antrum there is no evidence to recommend surveillance (quality of evidence: moderate; grade of recommendation: strong)</li> <li>Patients with IM at a single location have a higher risk of gastric cancer. However, this increased risk does not justify surveillance in most cases, particularly if a high-quality endoscopy with biopsies has excluded advanced stages of AG (quality of evidence: moderate; grade of recommendation: strong)</li> <li>In patients with IM at a single location but with a family history of gastric cancer, or with incomplete IM, or with persistent <i>H pylori</i> gastritis, endoscopic surveillance with chromoendoscopy and guided biopsies in 3 y may be considered (quality of evidence: low; grade of recommendation: weak)</li> <li>Patients with advanced stages of AG (severe atrophic changes or IM in both antrum and corpus, OLGA/OLGIM III/IV) should be followed up with a high-quality endoscopy every 3 y (quality of evidence: low; grade of recommendation: strong)</li> <li>Patients with advanced stages of AG and with a family history of gastric cancer may benefit from a more intensive follow-up (eg, every 1–2 y after diagnosis) (quality of evidence: low; grade of recommendation: weak)</li> <li>Patients with autoimmune gastritis may benefit from endoscopic follow-up every 3–5 y (quality of evidence: low; grade of recommendation: weak)</li> </ol>
British Society of Gastroenterology, 2019 <sup>39</sup>	<ol> <li>Surveillance every 3 y should be offered to patients diagnosed with extensive gastric atrophy or GIM, defined as that affecting the antrum and body (quality of evidence: low quality; grade of recommendation: strong)</li> <li>Surveillance in patients with gastric atrophy or GIM limited just to the gastric antrum is not recommended, unless there are additional risk factors, such as a strong family history of gastric cancer or persistent <i>H pylori</i> infection, then we suggest 3-yearly surveillance (quality of evidence: low; grade of recommendation: strong)</li> </ol>
Italian Society of Gastroenterology, 2019 <sup>5</sup>	<ol> <li>Patients with advanced stages of AG, ie, patients with atrophy or IM of at least moderate severity affecting both the antrum and corpus (stage III/IV OLGA or OLGIM) should undergo endoscopic surveillance every 3 y, ideally with high-quality endoscopy (evidence level: C; grade of recommendation: 1)</li> <li>Patients with AG, in particular when associated with PA, should receive endoscopic surveillance every 3–5 y (evidence level: B; grade of recommendation 2).</li> </ol>

#### Supplementary Table 1. Continued

Professional society	Recommendations
American Society of Gastrointestinal Endoscopy (ASGE), 2015 <sup>83</sup>	<ol> <li>ASGE suggests surveillance endoscopy for patients with GIM who are at increased risk of gastric cancer due to ethnic background or family history. Optimal surveillance intervals have not been extensively studied and should be individualized (quality of evidence: low; grade of recommendation: not provided)</li> <li>ASGE suggests endoscopy within 6 mo of the diagnosis of pernicious anemia or the development of upper gastrointestinal symptoms in patients with PA (quality of evidence: low; grade of recommendation: not provided)</li> <li>ASGE recommends endoscopic ultrasound for local staging of gastric carcinoids (quality of evidence: moderate; grade of recommendation: not provided)</li> <li>ASGE suggests endoscopic resection of small (&lt;1 cm) type 1 and type 2 gastric carcinoids that do not demonstrate aggressive features, such as angioinvasion, muscular wall invasion, high proliferative index, and or metastatic disease and endoscopic surveillance thereafter every 1–2 y (quality of evidence: low; grade of recommendation: not provided)</li> </ol>
Kyoto Global Consensus on <i>Helicobacter pylori</i> Gastritis <sup>2</sup>	<ol> <li>H pylori eradication may not completely eliminate the risk of gastric cancer. Patients who remain at risk, as defined by the extent and severity of atrophy, should be offered endoscopic and histologic surveillance (quality of evidence: high; grade of recommendation: strong)</li> <li>Comments: Long-term follow-up, such as regular endoscopic surveillance, should be based on estimating the risk of developing gastric cancer after <i>H pylori</i> eradication (ie, risk stratification). Cancer risk correlates with the extent and severity of AG and risk stratification should be confirmed using a validated histologic risk scoring systems, such as OLGA or OLGIM. In areas with proven expertise in endoscopic scoring, a system such as that of Kimura and Takemoto can be used initially, although histological confirmation is still recommended.</li> </ol>

NOTE. As indicated in the text, providers should recognize that a diagnosis of IM almost invariably implies underlying AG. Accordingly, guidelines on IM management are included. Recommendations on surveillance of dysplasia are not included and are beyond the scope of this Clinical Practice Update.